

Research Article

Tactics Optimization of Percutaneous Coronary Intervention in the Area of Bifurcation of the Anterior Descending Artery by Means of Cardiography from the Coronary Sinus

Shevchenko Yury Leonidovich, Ermakov Dmitry Yuryevich^{*}, Vakhrameeva Anastasia Yuryevna

St.George Clinic of Thorasic and Cardiovascular Surgery, Pirogov National Medical and Surgical Center, The Russian Federation, Moscow.

***Corresponding Author:** Ermakov Dmitry Yuryevich, St. George Clinic of Thorasic and Cardiovascular Surgery, Pirogov National Medical and Surgical Center, The Russian Federation, Moscow, E-mail: ermakov.hs@gmail.com

Received: 01 September 2020; **Accepted:** 08 September 2020; **Published:** 11 September 2020

Citation: Shevchenko Y.L., Ermakov D.Y., Vakhrameeva A.Y. Tactics Optimization of Percutaneous Coronary Intervention in the Area of Bifurcation of the Anterior Descending Artery by Means of Cardiography from the Coronary Sinus. *Cardiology and Cardiovascular Medicine* 4 (2020): 515-527

Abstract

Introduction: The aim of this investigation is to evaluate the possibilities of the method of cardiography from the coronary sinus (ECG-CS) in optimization of stenting bifurcation lesions (BL) of coronary arteries (CA).

Materials and Methods: 43 patients with stable CHD with pseudo-BL of the anterior descending artery (ADA) were included in this investigation. We placed a 10-canal electrode into their coronary sinus at the

beginning of percutaneous coronary intervention (PCI). Ischemic guidance was done with the WorkMate electrophysiological recording system.

Results: In 11 patients (25%) out of 43 with CHD, the diagonal branch (DB) compromatation and ischemia dynamics ($p < 0.05$) in intracardiac lead (CS 3-4) after ADA stenting were discovered according to ECG-CS. Nine patients (20.9%) underwent successful provisional-T-stenting, while a second stent was required for the other 2 patients.

Conclusion: ECG-CS provides the possibility to optimize coronary intervention in the area of CA bifurcation.

Keywords: Electrocardiography, ECG of the coronary sinus, Bifurcational lesion of the coronary arteries, Control of ischemia of myocardium

Abbreviations

ADA: Anterior descending artery

BL: Bifurcation lesion

CA: Coronary artery

CHD: Coronary heart disease

DB: Diagonal branch

ECG: Electrocardiography

ECG-CS: Electrocardiography from the coronary

sinus EE: Endocardial electrode

FFR: Fractional flow reserve

iFR: Instantaneous wave-free ratio

MV: Main vessel

MyI: Myocardial ischemia

PBA: Percutaneous balloon angioplasty

PCI: Percutaneous coronary intervention

RAS: Russian Academy of Sciences

SB: Side branch

Introduction

Bifurcation stenosis of the coronary arteries is referred to as a “complicated” lesion from the viewpoint of the interventional treatment of CHD, and accounts for 15-20% of the total number of atherosclerotic lesions of the coronary bed (CB) [7,10]. The difficulty in treating the condition is due to the multiple anatomic variants of bifurcation and hemodynamic changes during angioplasty, as these variants make it largely

treatment for all patients with a bifurcation lesion of CA [7, 10, 12]. The most notable shortcoming of the existing methods of bifurcation stenting is an extensive local “metallization” of a stented artery due to applying one stent to another, in addition to the disturbance of the safety of the polymer-drug layer of stents during operations. These current flaws are often the reasons for restenosis developing and that of arterial bifurcation thrombosis as well, reducing the clinical efficiency of bifurcation stenting in the future [12]. At present, the main strategy of endovascular treatment for most patients with BL is based on stenting in the main vessel (MV) of bifurcation. In the case of optimal results, the dilatation of both branches with the help of kissing angioplasty (provisional T-stenting) is typically used, whereas double stenting methods are used mainly in patients with unsatisfactory clinical angiographical results of the provisional T-stenting (D, F-type dissection, considerable angious pain with negative dynamics of the ECG, bloodstream < TIMI III on the side branch (SB) [7, 10, 12].

Thus, the main problem while choosing the optimal amount of intervention related to BL in most cases is obtaining an objective and exact evaluation of the degree of compromation of SB ostium after stenting in MV [10]. BL angiography is complicated to perform and interpret due to a number of reasons, such as the complicated geometry of CA, presence of other side branches, intercrossing of vessels, and eccentric growth of atherosclerotic plaque in SB. Nowadays during bifurcational intervention related to CA, to evaluate the functional importance of stenosis of SB, doctors use a method of invasive tests based on the concept of verifying ischemia via analysis of hemodynamic characteristics of intracoronary blood

flow in several separate areas of the coronary bed: fractional flow reserve (FFR) and instantaneous wave-free ratio (iFR) [10, 11].

Fractional flow reserve

The method of FFR has some limiting factors in order to be used in clinical practice. Therefore, one FFR measuring elongates the total time of intervention (7 minutes), the efficient dose of radiation (2.8 mSv), and the volume of the introduced radio-opaque contrast agent (35 mL) [17]. Nevertheless, the main limit of using FFR is the necessity of a parenteral injection of vasodilator, as this is related to the risk of developing different side effects such as a sense of heat in the thoracic area, and the induction of life-threatening ventricular disturbances of heart rate [17]. Due to these factors, we do not do FFR for some patients. Thus, in 2017, according to the data given by the American College of Cardiology, doctors in the U.S. evaluated FFR during coronary intervention only in 6.1% of cases [16].

Instantaneous wave-free ratio

The method of detecting iFR cannot be completely validated with the aim of using it as a separate method of detecting myocardial ischemia (MyI) due to the characteristics of coronary blood flow in the area of CA stenosis. In 2020, we still do not have randomized trials where they compare the results of PCI on the basis of functionally evaluating stenosis through iFR to determine intervention tactics using angiographical data and optimal therapy. Likewise, there are very few investigations dealing with the hybrid protocol FFR/iFR, so it is difficult to prove this protocol's benefits, and the procedures of finding MyI are complicated and elongated, which is why FFR/iFR is rarely used in practice in the catheterization laboratory

[11]. Adding to the difficulty, methods of determining iFR and FFR imply complicated and elongated manipulations, and special instruments should be used for CB at different stages of intervention [13, 15].

Electrocardiography from the coronary sinus

A prospective alternative invasive test for optimizing intervention tactics in the area of CA bifurcation is the use of a new electrophysiological method of finding MyI – electrocardiography from the coronary sinus. This method was elaborated, suggested and used by Professor Yu.L. Shevchenko in 2019 at Pirogov National Medical and Surgical Center (The Russian Federation, Moscow) [15]. The exactness of ECG-CS relative to finding ischemia of myocardium during surgical intervention dealing with the major coronary artery has been described by Yu.L. Shevchenko et al. over the course of 2019 and 2020 in some of his articles [13,14,15]. According to ROC-analysis done by Yu.L. Shevchenko et al. in 2020, the sensibility of the ECG-CS method in the case of depression arising in ST-segment was 79.5%, with 100% specificity. In the case of registering ST-segment elevation on the intracardiac cardiogram, the sensibility of the method was 83%, with 100% specificity [13].

Fundamental foundation of the possibility of using the ECG method from the coronary sinus to find ischemia of myocardium

From the viewpoint of pathological physiology, coronary stenting of the main vessel with the successive compromation of the SB ostium is an equivalent of stress for myocardium, due to the fact that cardiomyocytes are not yet ready for acute ischemia. Shifting the ion gradients of cells in the area of hypoperfusion determines the change of the heart's electric field analyzed by means of an

electrophysiologic recording station [2, 4, 8]. According to theoretical and experimental models of the cardioelectric field, the formation of systolic and diastolic flows injuring the myocardium in the case of ischemia can have four possible types of distribution of potential: the rest potential (RP) in the area with ischemia is less (according to module) when compared to the areas with the normal perfusion – hypopolarization; the rest potential in the injured area is higher (according to module) when compared to RP in the area with the normal perfusion – hyperpolarization; action potential (AP) of the pathological area is less when compared to AP of the healthy area – hypodepolarization; and AP of the injured area is higher when compared to AP of the healthy area – hyperdepolarization. In this situation synergism of the first and third types of potential shifting is possible [2, 3, 4, 5, 8]. Placing an endocardial electrode (EE) into the CS provides the possibility to discover potential differences in the couples of cathode-anode electrodes at the moment of reducing coronary perfusion which is found in intracardiac leads of ECG, such as ST-segment shifting relative to an isoline. The amplitude of deviation is correlated with the degree of ischemia, and the deviation's direction (depression, elevation) is correlated with the localization of the ischemic center and the charge of the injured area [13]. Thus, we have the aim to evaluate the possibilities of the method of electrocardiography from the coronary sinus to optimize tactics of stenting CA bifurcation lesions.

Materials and methods

Study population

43 patients (100%) who have stable CHD with a pseudo-bifurcation lesion of ADA and without hemodynamically important stenosis of the diagonal

branches (DB) have been included in this investigation. For these 43 patients we performed PCI according to the plan between 2018-2020 at Pirogov National Medical and Surgical Center. All the patients signed an informed consent to take part in the trial. The independence ethics committee of Pirogov National Medical and Surgical Center approved the authors' desire to hold a trial. The criteria to exclude patients from the experiment were the following: unstable stenocardia, disturbance of heart rate, mitral insufficiency, degree III-IV, disturbance of renal function (creatinine >200 $\mu\text{mol/L}$), contraindication to have standard antiplatelet therapy, coronary artery bypass grafting in anamnesis, and an occluding lesion of the CA.

Standard functional intraoperation follow-up of a patient's condition

Doctors performed PCI according to the standard method on the background of a constant follow-up of ECG in three standard leads and in three augmented leads of the extremities of a patient, along with pulse oximetry and the indirect measuring of blood pressure on a 5-10 minute interval with the help of the multiple-parameter configured Datex-Ohmeda Cardiocap 5 monitor (GE).

ECG from the coronary sinus

The WorkMate (St. Jude Medical) electrophysiological recording system was used in our trial for carrying out invasive intraoperation screening of myocardial ischemia. The catheterization of the CS was done via the subclavical vein by placing a 7F introducer. Under the guidance of X-ray an endocardial 10-canal electrode CS was placed into the CS in the left anterior oblique projection. In order to obtain exact diagnostic results related to myocardial ischemia, we used the

bipolar method of the system with the following set up: joining of electrodes into five cathode-anode couples with the frequency range 30-500 Hz, a 1 cm cut-off signal, and amplitude 0.3 mV/cm. The digital analysis of the obtained data was carried out with the EP WorkMate Recording System computer program, version 4.3.2.

Algorithm of performing percutaneous coronary intervention

During the first stage of intervention, the type of coronary bed lesion (the large diameter of the lateral branches in the area of bifurcation, absence of considerable stenosis of the DB ostium from the viewpoint of hemodynamics before the intervention, the low risk and shifting of atheromatous masses) and constant follow-up on the myocardial ischemia through ECG-CS made it possible to perform stenting of the main branch with the protection of a DB coronary guide wire without additional manipulations for all the patients. Unless angiography discovered considerable DB stenosis, we performed bifurcation coronary intervention using the method of provisional T-stenting with percutaneous balloon angioplasty (PBA) of DB ostium by means of kissing-dilatation with two balloon catheters. In certain cases, such as if the kissing-dilatation was inefficient, a considerable residual stenosis of the DB ostium was preserved, the blood flow of the side branch was lower than TIMI III, SB dissection type D, F was developing, or there were negative dynamics of ECG-CS, we performed a total bifurcation T-stenting. The stent was placed by means of the coronary guide wire in the diagonal branch, starting from the ostium. The optimization of the stented area was done by means of kissing-dilatation, using two balloon catheters. After PCI the control

angiography was performed in at least two orthogonal projections, and then analysis of ischemic dynamics was done. If the ECG-CS results are satisfactory, the instruments are usually removed.

Statistics

We calculated statistical data using PC MSI by means of Microsoft Excel, and carried out the statistical analysis of data using Statistica 10 for Windows (StatSoftInc., USA). Our aim was to obtain tables, diagrams, graphs and analytical values: the structure (p) of average value (M) and the standard deviation (\pm sd). Quantitative variables have been described by the following: the number of patients, average arithmetical value (M), a standard deviation from the average arithmetical value, the 25-th and 75-th percentiles, and the median. The difference is considered statistically reliable if the mistake is $p < 0.05$. If p is less than or equal to the required level, it means that the result is statistically reliable. The data is shown in the diagrams below.

Results

We have made a CHD diagnosis for all 43 patients (100%) as a result of clinical investigation, taking into consideration complaint analysis, anamnesis of disease, and objective methods of investigation. Clinical and angiographic data of patients are presented in **Tables 1** and **2**. Table 1 lists the FC (functional class) of angina pectoris by NYHA but should be listed by 'CCS' (Canadian Cardiovascular Society).

Criteria		Patients number
Number of patients		43
Males		31 (72.1%)
Females		12 (27.9%)
Age		56.3±4.2
FC (NYHA)	I	0
	II	16 (37.2%)
	III	27(62.8%)
	IV	0
Hypertension		28 (65.1%)
Diabetes mellitus		4 (9.3%)
Hyperlipidemia		30 (69.8%)
Obesity		21 (48.8%)
Smoking		19 (44.2%)

Table 1: Pre-operation characteristics of patients, according to anamnesis data.

All the diagonal branches in the BL area are important from the standpoint of hemodynamics: the diameter of the DB ostium is 2.46 ± 0.23 mm. DB stenosis degree is $22 \pm 19.3\%$ (**Table 2**).

Values	(n=43)
ADA stenosis degree, %	79±8.1
ADA lesion length, mm	9.2±2.4
Reference ADA diameter, mm	3.0±0.4
SYNTAX Score I	8.07±1.94
Medina classification	
1.1.0	26 (60.4%)
1.0.0	6 (14%)
0.1.0	11 (25.6%)
Diameter stenosis of DB ostium, %	22±19.3
Diameter of DB ostium, mm	2.46±0.23

Table 2: Angiographic characteristics of patients

The proper criteria of ischemia, determined through ECG-CS, are the following: ST-segment changes are higher than 0.1 mV. After the electrode was placed into the CS and until instruments were introduced into the coronary bed, we did not observe any ischemic changes (p=NS). In **Table 3**, the dynamics of ST-segment during intervention into the ADA in the area of bifurcation are shown. During balloon inflation and ADA stenting using an endocardial electrode, the ischemic dynamics (p<0.05) in intracardiac CS 1-2 and CS 3-4 leads were registered. Superficial ECG changes (p<0.05) are shown in I lead (**Table 3**). After ADA stenting for 32 patients, although there had been angiographic signs of exacerbating stenosis of the DB ostium, ischemic changes were not registered in the superficial ECG and ECG-CS. Thus, we decided to stop PCI. In 11 patients after ADA stenting ischemic

dynamics (p<0.05) in CS 3-4 lead were registered (**Table 4**). The minimal depression in CS 3-4 lead was 0.09 mV, the maximal depression 0.11 mV, and elevation 0.1 mV and 0.15 mV, respectively (A). In 32 patients we did not find ischemic changes to the ST-segment (B). The maximal depression, found in CS 3-4 lead, was 0.06 mV, and the maximal elevation was 0.06 mV (**Figures 1 and 2**).

	State of rest (n = 43)		Balloon inflation (n = 25)		Stent placing			
					Patients with balloon inflation (n = 25)		Patients without balloon inflation (n = 18)	
(mV)	depression	elevation	depression	elevation	depression	elevation	depression	elevation
Superficial ECG								
I	0.04±0.01	0.03±0.01	0.07±0.02*	0.06±0.03*	0.09±0.02*	0.1±0.02*	0.1±0.02*	0.1±0.03*
II	0.03±0.01	0.03±0.01	0.04±0.01	0.06±0.02	0.07±0.02	0.06±0.03	0.08±0.01	0.06±0.03
III	0.03±0.02	0.04±0.01	0.03±0.01	0.03±0.01	0.04±0.02	0.04±0.01	0.03±0.01	0.05±0.01
aVR	0.02±0.01	0.03±0.01	0.02±0.01	0.03±0.01		0.05±0.01		0.03±0.01
aVL	0.04±0.02	0.03±0.01	0.06±0.01	0.04±0.01	0.07±0.01	0.06±0.03	0.07±0.01	0.07±0.02
aVF	0.02±0.01	0.02±0.01	0.03±0.02	0.03±0.01	0.05±0.02		0.06±0.01	
Intracardial ECG								
CS 1-2	0.05±0.01	0.03±0.02	0.11±0.02*	0.12±0.04*	0.11±0.01*	0.14±0.03*	0.11±0.02*	0.15±0.03*
CS 3-4	0.03±0.02	0.04±0.01	0.12±0.02*	0.11±0.03*	0.11±0.02*	0.12±0.02*	0.12±0.02*	0.12±0.02*
CS 5-6	0.04±0.02	0.03±0.01	0.04±0.02	0.07±0.01	0.05±0.02	0.07±0.03	0.06±0.02	0.04±0.02
CS 7-8	0.03±0.01	0.05±0.01	0.04±0.02	0.05±0.02	0.04±0.02	0.03±0.02	0.05±0.02	0.05±0.03
CS 9-10	0.03±0.01	0.04±0.02	0.05±0.01	0.03±0.01	0.04±0.02	0.05±0.03	0.04±0.04	0.05±0.04

* - p<0,05

Table 3: Ischemic dynamics of ST-segment during intervention into ADA in the area of bifurcation

(mV)	After ADA stenting			
	(n = 32)		(n = 11)	
	depression	elevation	depression	elevation
Superficial ECG				
I	0.04±0.01	0.05±0.01	0.05±0.01	0.05±0.03
II	0.04±0.02	0.04±0.02	0.04±0.02	0.04±0.02
III	0.04±0.03	0.05±0.03	0.03±0.01	0.04±0.01
aVR		0.03±0.04		0.03±0.01
aVL	0.03±0.02	0.03±0.02	0.05±0.02	0.04±0.01
aVF	0.03±0.01		0.03±0.01	
Intracardial ECG				
CS 1-2	0.03±0.01	0.04±0.02	0.06±0.02	0.07±0.01
CS 3-4	0.03±0.01	0.03±0.01	0.1±0.01*	0.12±0.01*
CS 5-6	0.04±0.02	0.04±0.01	0.06±0.02	0.07±0.02
CS 7-8	0.02±0.01	0.03±0.01	0.03±0.01	0.03±0.01
CS 9-10	0.02±0.01	0.04±0.02	0.03±0.01	0.04±0.02

* - p<0.05

Table 4: ST-segment dynamics after stenting of ADA in the area of bifurcation

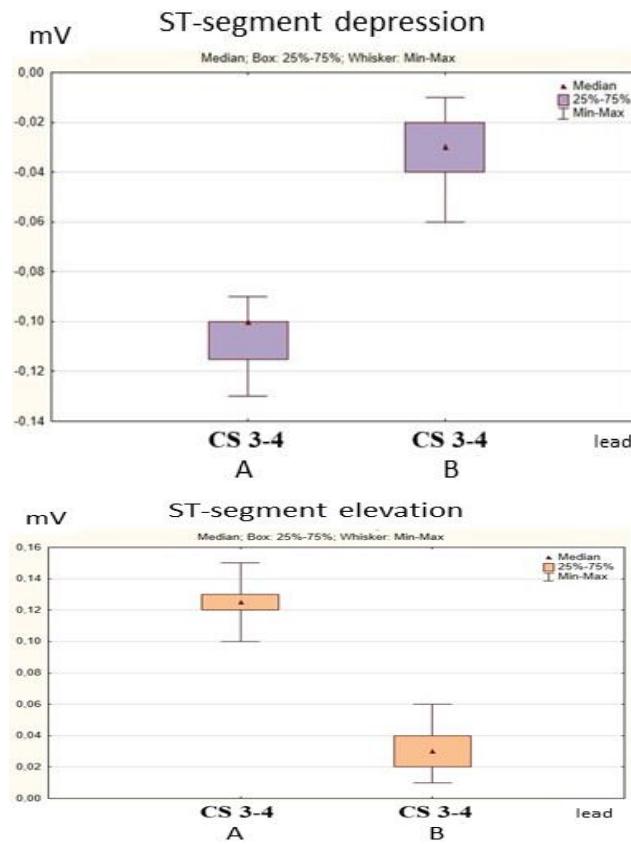

Figure 1: Dynamics of ST segment ECG-CS after ADA stenting (A – SB comprometation, B – absence of ischemic changes).

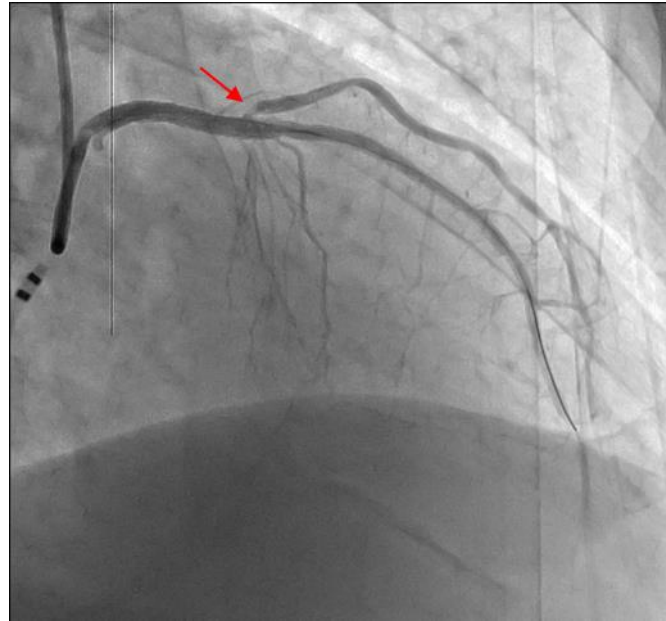

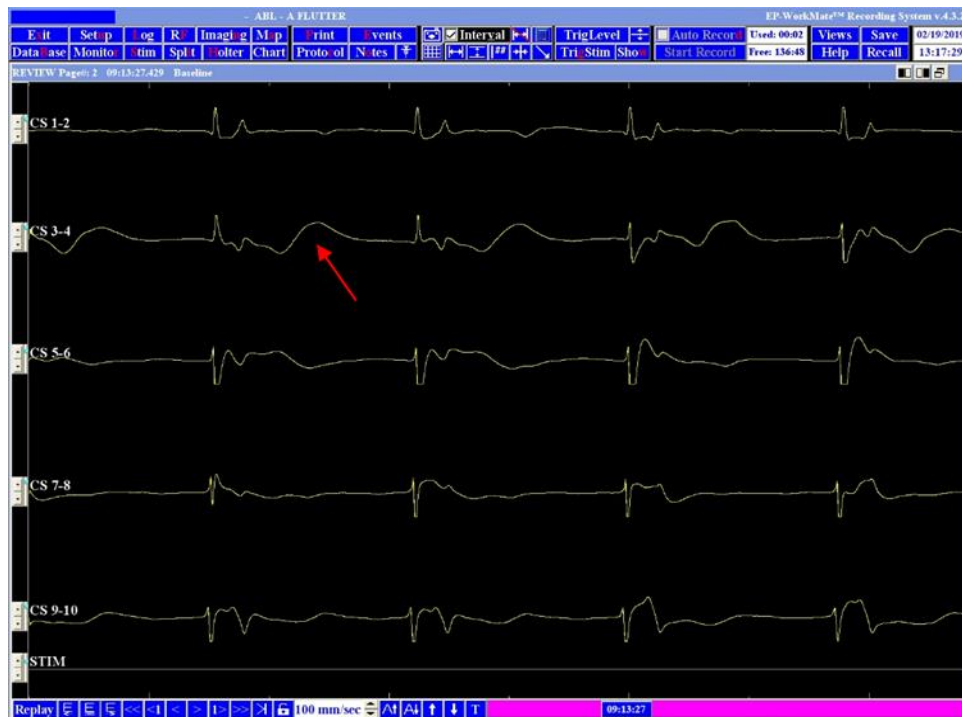

Figure 2: The typical view of DB comprometation during angiography and ECG-CS (ST-segment elevation up to 0.2 mV in CS 3-4 lead)

Taking several things into consideration, such as the clinical presentation, the angiographic data of worsening DB stenosis, and the ischemic changes in the intracardiac ECG, we decided to perform T-stenting of the DB ostium with PBA by means of the kissing-dilatation method (**Table 5**). After PBA of the DB ostium, done by the standard method and according to intracardiac ECG, ischemic changes were not registered for 9 patients (p=NS). In 2 patients, despite angioplasty of the LB ostium, angiographic signs of residual stenosis of the SB and depression in CS 3-4 led up to 0.12 mV and the patients experienced

pain in the retrosternal area. We thus decided to perform the total T-stenting of the DB. After the operation, the dynamics of the ST-segment were not registered in 11 patients.

After coronary stenting, none of the patients complained about stenocardia; when hemostasis occurred, we transferred all the study's patients into the intensive care ward for a day to allow for dynamic follow-up. During their time in intensive care, every patient's condition was evaluated as stable, in regards to functional (the standard dynamic ECG in 12 leads) and clinical criteria. Angiography was not required. After one day, each patient was transferred back to our department.

	Intervention in the area of DB				At the end of intervention	
	Patients with balloon inflation (n = 6)		Patients without balloon inflation (n = 5)		(n = 11)	
(mV)	depression	elevation	depression	elevation	depression	elevation
Superficial ECG						
I	0.1±0.02*	0.1±0.01*	0.11±0.02*	0.11±0.01*	0.03±0.01	0.04±0.01
II	0.05±0.01	0.03±0.01	0.02±0.01	0.03±0.03	0.03±0.02	0.03±0.02
III		0.06±0.02		0.05±0.03	0.03±0.01	0.04±0.02
aVR		0.04±0.01		0.04±0.02	0.06±0.01	0.02±0.01
aVL	0.05±0.02	0.05±0.01	0.04±0.02	0.05±0.02	0.02±0.02	0.02±0.02
aVF	0.03±0.01	0.02±0.01	0.05±0.01	0.03±0.01	0.02±0.011	
Intracardiac ECG						
CS 1-2	0.1±0.03*	0.11±0.02*	0.11±0.03*	0.11±0.03*	0.02±0.01	0.03±0.01
CS 3-4	0.11±0.01*	0.11±0.02*	0.12±0.02*	0.11±0.01*	0.04±0.01	0.03±0.01
CS 5-6	0.05±0.03	0.07±0.02	0.05±0.01	0.06±0.03	0.04±0.01	0.05±0.01
CS 7-8	0.05±0.01	0.04±0.02	0.04±0.01	0.03±0.03	0.04±0.01	0.03±0.01
CS 9-10	0.04±0.02	0.05±0.02	0.03±0.02	0.02±0.01	0.02±0.01	0.02±0.02

* - p<0.05

Table 5: ST-segment dynamics during intervention in the area of DB ostium

Discussion

The most pertinent problem of PCI in the area of bifurcation when using the method of stenting with a double-guide-wire technique and provisional T-

stenting is evaluating the functional importance of the SB for myocardium. The hemodynamic importance of ostium stenosis, unaccompanied by either reliable ischemic changes according to a standard ECG or if

blood flow is lower than TIMI III, has not yet been determined. The problem of whether balloon angioplasty should be performed or not remains difficult. On one hand, it is necessary to acknowledge angiography's limitations, which often result in an underestimation of the stenosis, while on the other hand, we should keep in mind the dissection risk and a successive and necessary transition to PCI with double-stenting, which increases the risk of SB restenosis in the future [7, 10,12]. FFR and iFR methods used nowadays to optimize the tactics of coronary intervention have a number of limiting factors and restrictions [11,17]. The perspective alternative to invasive stress tests is introducing the method of ECG from the coronary sinus in order to determine the optimal volume of coronary intervention in the area of CA bifurcation [13,14,15]. In the area of ADA blood supply, reliable dynamics of ST-segment during intervention were registered in the CS 1-2 lead and in the CS 3-4 lead of the endocardial electrode. During the blocking of blood flow, the minimal ST-segment shifting according to the module was 0.09 mV, and the maximal shifting 0.2 mV. We did not find a difference in amplitude of the ST-segment in patients with pre-dilatation of stenosis and in those patients who had direct coronary stenting.

The results we obtained during this study completely correspond to the results of the trial held by Yu.L. Shevchenko et al. (2019, 2020), and they confirm the positive results of the use of ECG-CS [13,14,15]. The intracardiac CS 3-4 lead bears responsibility for the ischemic dynamics in the area of blood supply of the diagonal branch of the ADA, and corresponds to the topographic characteristics of the coronary sinus and the topic of the myocardial perfusion of the diagonal branches of the ADA [13].

The results of our trial (taking the exactness of ECG-CS relative to ischemia of myocardium in case of compromatation of the side branch of CA into consideration) also correlate with the data we have seen in global medical literature. In his article, Ahn J. et al. (2012) mentioned that in patients having CHD with BL (stenosis of SB before the operation was in $34.8\pm 17.8\%$ of cases), 17.8% of lateral branches had hemodynamically reliable stenosis of BL according to FFR after MV stenting [1]. In the trial conducted by Kang S.J. et al. (2013), Kang noted that after the coronary stenting of the main vessel in patients with BL (SB stenosis before the operation was in $24.8\pm 16.0\%$ of cases), 15% of their lateral branches required additional intervention on the basis of FFR index [9].

In our trial, the use of ECG-CS gave us the possibility to avoid additional intervention in 32 (74.4%) patients who had CHD with MV stenting, having SB protection by a guide wire. In patients who had DB compromatation, the use of the data from intracardiac ECG was helpful to determine the necessary volume of coronary intervention: for 9 patients (20.9%) we performed provisional T-stenting; in 2 (4.6%) patients we found indicators to use a double-stenting method of PCI.

The ECG-CS method has an exactness relative to myocardial ischemia with invasive loading tests in the case of bifurcational interventions related to pseudo-bifurcation lesions of CA [1,9]. Additionally, the ECS-CS method does not have limitations that are typical to FFR and iFR [13].

Therefore, we can say that this brand new approach to determining stenting tactics of bifurcational lesions of CA using ECG-CS is effective.

Limitations related to the investigation

There are no limitations related to the investigation.

Recommendations

- It is recommended to use the ECG-CS method in the case of coronary intervention in the area of CA bifurcation if you have the necessary equipment with the described modes.
- The diagnostic criteria of ischemia in the area of blood supply of the ADA diagonal branch is the depression or elevation of the ST segment more than 0.1 mV in the intracardiac CS 3-4 lead of a standard 10-canal electrode.

Conclusion

- Electrocardiography from the coronary sinus is a new and efficient method of optimizing tactics of percutaneous coronary intervention in the area of bifurcation of coronary arteries.
- ECG-CS provides the possibility to determine the degree of SB compromatation in the area of CA bifurcation using a single-stent approach to PCI in patients with stable CHD who have relative indicators.
- The use of the ECG-CS method provides the possibility to discover patients with coronary atherosclerosis when the area of CA bifurcation has a lesion and when it is not possible to avoid the transition to a double-stenting PCI method.

Conflict of interests

The authors have confirmed the absence of relations that could be interpreted as conflicts of interest.

Financing

This investigation has not received any grant from the governmental, commercial or non-commercial sector.

References

1. Ahn JM, Lee JY, Kang SJ, Kim YH, Song HG, et al. Functional assessment of jailed side branches in coronary bifurcation lesions using fractional flow reserve. *JACC: Cardiovascular Interventions* 5 (2012): 155-61.
2. Aid Aidu EA, Trunov VG, Titomir LI, Tysler M, Turzova M, Szathmary V. Electrocardiographic ST segment changes as an indicator for localization of injury potentials. A computer simulation study. *Kardiologia* 15 (2006): 21-24.
3. Aras K, Burton B, Swenson D, et al. Spatial organization of acute myocardial ischemia. *J Electrocardiology* 49 (2016): 323-336.
4. Barth TJ, Griebel M, Keyes DE, et al. Computing the electrical activity in the heart. Berlin, Heidelberg: Springer-Verlag (2006): 307.
5. Burton BM, Aras KK, Good WW, et al. Experimentally derived ischemic zone source representations. *J. Electrocardiology* 51 (2018): 725-733.
6. Fallahi A, Khorram HG, Kokabi A. Electrocardiogram signal generation using electrical model of cardiac cell: application in cardiac ischemia. *J Med Eng & Tech* 43 (2019): 1-10.

7. Gao XF, Zhang YJ, Tian NL, et al. Stenting strategy for coronary artery bifurcation with drug-eluting stents: a meta-analysis of nine randomised trials and systematic review. *EuroIntervention* 10 (2014): 561–569.
8. Johnston BM, Coveney S, Chang ETY, et al. Quantifying the effect of uncertainty in input parameters in a simplified bidomain model of partial thickness ischemia. *Med Biol Eng and Computing* 56 (2018): 761–780.
9. Kang SJ, Kim WJ, Lee JY, et al. Hemodynamic impact of changes in bifurcation geometry after single-stent cross-over technique assessed by intravascular ultrasound and fractional flow reserve. *Catheter Cardiovasc Interv* 82 (2013): 1075-1082.
10. Mallidi J, Lotfi A. Fractional Flow Reserve for the Evaluation of Tandem and Bifurcation Lesions, Left Main, and Acute Coronary Syndromes. *Interv Cardiol Clin* 4 (2015): 471-480.
11. Neumann FJ, Sousa-Uva M, Ahlsson A, et al. 2018 ESC/EACTS Guidelines on myocardial revascularization. *Eur Heart J* 40 (2019): 87-165.
12. Niemela M, Kervinen K, Erglis A, et al. Randomized comparison of final kissing balloon dilatation versus no final kissing balloon dilatation in patients with coronary bifurcation lesions treated with main vessel stenting: the Nordic-Baltic Bifurcation Study III. *Circulation*. 123 (2011): 79–86.
13. Shevchenko YL, Ermakov DY. A New Invasive Method of Continuously Monitoring Myocardial Ischemia in Interventional Cardiology – Electrocardiography from the Coronary Sinus. *Cardiology and Cardiovascular Medicine* 4 (2020): 191-202.
14. Shevchenko Yu.L, Marchak DI, Gerashchenko AV, et al. Preoperative preparation and electrophysiological monitoring of the myocardium state, with heart endovascular interventions. *International Conference Scientific research of the SCO countries: synergy and integration. Participants' reports in English. Part 1* (2019): 159-167.
15. Shevchenko YuL, Sveshnikov AV, Marchak DI, et al. Electrocardiography of the coronary sinus in intracardiac interventions (in Russian). *Bull Pir Nat Med & Surg Cent* 14 (2019): 4-11.
16. Shlofmitz E, Jeremias AFFR in 2017: Current Status in PCI Management. *acc.org: ACC Homepage* (2017). URL: <https://www.acc.org/latest-in-cardiology/articles/2017/05/25/08/34/ffr-in-2017-current-status-in-pci-management>.
17. Soares A, Brown DL. The fallacies of fractional flow reserve. *International Journal of Cardiology* 302 (2019): 34-35.



This article is an open access article distributed under the terms and conditions of the [Creative Commons Attribution \(CC-BY\) license 4.0](https://creativecommons.org/licenses/by/4.0/)